

Letters to the Editor e321

should be paid to unexpected side-effects, including polyenthesitis, during the treatment with dupilumab.

M. Ishibashi, <sup>1</sup> D. Honda, <sup>1,\*</sup> Y. Tabuchi, <sup>2</sup> K. Kabashima <sup>1</sup> Department of Dermatology, Kyoto University Graduate School of Medicine, Kyoto, Japan, <sup>2</sup>Department of Rheumatology and Clinical Immunology, Kyoto University Graduate School of Medicine, Kyoto, Japan

\*Correspondence: T. Honda. E-mail: hontetsu@kuhp.kyoto-u.ac.jp

## References

- 1 Beck LA, Thaci D, Hamilton JD, et al. Dupilumab treatment in adults with moderate-to-severe atopic dermatitis. N Engl J Med 2014; 371: 130–139.
- 2 Cork MJ, Thaci D, Eichenfield LF, et al. Dupilumab in adolescents with uncontrolled moderate-to-severe atopic dermatitis: results from a phase IIa open-label trial and subsequent phase III open-label extension. Br J Dermatol 2019; 182: 85–96.
- 3 Tracey EH, Elston C, Feasel P, et al. Erythrodermic presentation of psoriasis in a patient treated with dupilumab. JAAD Case Rep 2018; 4: 708–710.
- 4 Willsmore ZN, Woolf RT, Hughes C, et al. Development of inflammatory arthritis and enthesitis in patients on dupilumab: a case series. Br J Dermatol 2019; 181: 1068–1070.
- 5 de Wijs LEM, van der Waa JD, de Jong PHP, Hijnen DJ. Acute arthritis and arthralgia as an adverse drug reaction to dupilumab. *Clin Exp Derma*tol 2019. https://doi.10.1111/ced.14050 [Epub ahead of print]
- 6 Balint PV, Terslev L, Aegerter P, Bruyn GAW, Chary-Valckenaere I, Gandjbakhch F, et al. Reliability of a consensus-based ultrasound definition and scoring for enthesitis in spondyloarthritis and psoriatic arthritis: an OMERACT US initiative. Ann Rheum Dis 2018; 77: 1730–1735.
- 7 Guenova E, Skabytska Y, Hoetzenecker W, et al. IL-4 abrogates T(H)17 cell-mediated inflammation by selective silencing of IL-23 in antigen-presenting cells. Proc Natl Acad Sci U S A 2015; 112: 2163–2168.

DOI: 10.1111/jdv.16239

## Vulvar endometriosis. A clinical, histological and dermoscopic riddle

Editor

Endometriosis is characterized by the presence of functional endometrial tissue in ectopic sites such as ovaries, fallopian tubes and pelvic peritoneum. Rare extra-pelvic localizations are possible, including skin involvement. Cutaneous endometriosis is divided into primary and secondary endometriosis. The latter occurs on scar tissue, mostly following caesarean section. Endometriosis may present cyclical pain, bleeding and swelling depending on the menstrual cycle even though most cases are asymptomatic.

A 69-year-old woman presented with a 2.5 cm diameter, brownish plaque on the left labia minora of her vulva. This formation has been present for about 20 years but has gradually increased over the last few months with mucous and blood

secretions. The patient denied symptoms. The plaque presented a medial blackish macule and a small central ulcer (Fig. 1a).

Dermoscopic examination showed a brownish background, with globules arranged both irregularly and featuring parallel and ring-like patterns. A fusiform, blue-greyish structureless area was sited on the medial side (Fig. 1b,c). No atypical vessels were found. A melanotic or melanocytic lesion was suspected.

A biopsy was performed. Histopathology showed proliferation of spindle stromal cells and presence of macrophages (CD68+) filled with pigments, undergoing a ciliate epithelium (Fig. 1b). Search for melanocytic markers, namely S100 and MLA, was negative, while a positive Perls reaction for iron revealed the nature of the intracellular pigment. Considering the presence of the ciliate epithelium, search for estrogenic receptor (ER) and CD10, a marker of endometrial stroma, was performed and resulted positive (Fig. 2b,c). A diagnosis of endometriosis was made.

Vulvar endometriosis is a rare condition, and its diagnosis can be difficult. Main differential diagnoses include mucous cysts, Bartholin's cysts or abscesses, epidermal inclusion cysts, Skene's duct cysts, lipomas, fibromas, fibromyomas, vascular tumours and squamous cell carcinomas. So far, no dermoscopic description of vulvar endometriosis has been reported. Only a few cases of primary skin endometriosis have been described, without well-defined and univocal dermoscopic features. Skin endometriosis may show the presence of homogeneous reddish

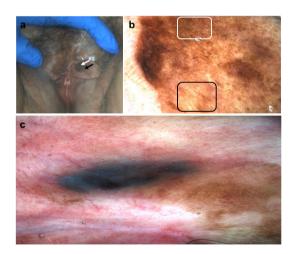

**Figure 1** (a) Clinical presentation of the brownish plaque located on the patient's left labia minora; black arrow indicates the brown part on the outside, white arrow indicates the medial blackish macule; (b) dermoscopy of a brown area of the lesion [corresponding to the black arrow in (a)] showing a brownish background with globules arranged in an irregular distribution as well as in parallel [black rectangle] and ring-like [white rectangle] patterns; (c) dermoscopic image of the blue-greyish, structureless, medial area [corresponding to the white arrow in (a)].

e322 Letters to the Editor

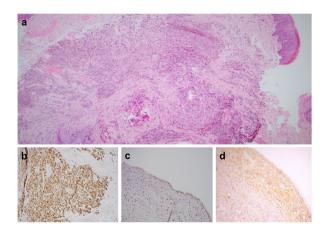

**Figure 2** (a) Histological features of the reported case of vulvar endometriosis (haematoxylin and eosin, magnification ×20); (b) positive staining with CD68 (magnification ×10); (c) positivity of search for estrogenic receptor on the ciliate epithelium (magnification ×20); (d) CD10 staining (magnification ×20).

pigmentation with<sup>1</sup> or without<sup>2</sup> small, defined structures characterized by a deeper red hue, called "red atolls". In one case, amorphous brown areas interspersed by normal skin network, mimicking melanocytic lesions, have been described.<sup>2</sup> Some authors found dotted vessels homogeneously distributed over milky-red areas with undefined structures.<sup>3</sup> Several factors, including fluctuation of serum hormonal levels, topography and histological subtype, further concur to this pleomorphic presentation. For example, in a case of umbilical endometriosis the dermoscopic features changed in the transition from follicular to luteal phase.<sup>4</sup> In a scar endometriosis, dermoscopy showed a tree-like appearance with parallel distribution of pigments over the scar area (branches-like) and in circles in the criptae of the papillomatous surface (fruits-like).<sup>5</sup>

Histopathology is also widely changeable depending on the endometrial phase in which the biopsy is performed. Cytomorphology of the glandular structures as well as intraluminal content varies cyclically. Dermal fibroblast proliferation presents as spindle-shaped cells. Haemosiderinic macrophages may be present in the dermis, representing the late stage of prior bleeding. Staining with CD10, which is diffusely expressed in the cytoplasm of endometrial stroma, can be helpful in the case of lack of glands and/or uncertainty about the origin of the stroma, like in skin endometriosis. ER and progesterone receptor (PR) immunostains show strong nuclear positivity in the glands and stroma.<sup>6</sup>

In conclusion, clinical diagnosis of skin endometriosis may be challenging. Dermoscopic assessment can be of little help, due to the extreme variety of its dermoscopic features. The vulvar case described confirms the remarkable variability and unspecificity of dermoscopic patterns of endometriosis. Biopsy with staining for ER, PR and CD10 is therefore mandatory for diagnosing and ruling out malignant conditions.

M. Corazza,<sup>1</sup> N. Schettini,<sup>1</sup> M. Pedriali,<sup>2</sup> G. Toni,<sup>1</sup>
A. Borqhi<sup>1,\*</sup>

<sup>1</sup>Department of Medical Sciences, Section of Dermatology and Infectious Diseases, University of Ferrara, Ferrara, Italy, <sup>2</sup>Operative Unit of Surgical Pathology, Azienda Ospedaliera - Universitaria, University of Ferrara, Ferrara, Italy

\*Correspondence: A. Borghi. E-mail: alessandro.borghi@unife.it

## **References**

- 1 De Giorgi V, Massi D, Mannone F, Stante M, Carli P. Cutaneous endometriosis: non-invasive analysis by epiluminescence microscopy. *Clin Exp Dermatol* 2003; 28: 315–317.
- 2 Jaime TJ, Jaime TJ, Ormiga P, Leal F, Nogueira OM, Rodrigues N. Umbilical endometriosis: report of a case and its dermoscopic features. *An Bras Dermatol* 2013; 88: 121–124.
- 3 Buljan M, Arzberger E, Šitum M, Franceschi N, Zalaudek I. The use of dermoscopy in differentiating Sister Mary Joseph nodule and cutaneous endometriosis. *Australas J Dermatol* 2019; 60: e233–e235.
- 4 Costa IM, Gomes CM, Morais OO, Costa MC, Abraham LS, Argenziano G. Cutaneous endometriosis: dermoscopic findings related to phases of the female hormonal cycle. *Int J Dermatol* 2014; 53: e130–e132.
- 5 Tognetti L, Cinotti E, Tonini G et al. New findings in non-invasive imaging of cutaneous endometriosis: dermoscopy, high-frequency ultrasound and reflectance confocal microscopy. Skin Res Technol 2018; 24: 309–312.
- 6 Farooq U, Laureano AC, Miteva M, Elgart GW. Cutaneous endometriosis: diagnostic immunohistochemistry and clinicopathologic correlation. *J Cutan Pathol* 2011; 38: 525–528.

DOI: 10.1111/jdv.16257

## Pemetrexed-induced oedema of the eyelids and scalp in a patient with metastatic lung cancer

Editor

Pemetrexed is an anti-metabolite that targets multiple enzymes in the folate pathway, and it is indicated in the treatment of locally advanced or metastatic non-small-cell lung carcinoma and malignant pleural mesothelioma. On September 2008, the U.S. Food and Drug Administration approved its use in combination with cisplatin for the initial treatment of patients with stage IIB/IV non-squamous non-small-cell lung carcinoma. The main toxicities associated with pemetrexed are myelosuppression and skin reactions. However, cutaneous adverse events are inaccurately reported in the literature as a rash or skin eruption. We report the clinical description of severe oedema confined to the eyelid and the scalp in a patient receiving treatment with pemetrexed.