ADVANCES IN HEART FAILURE

Expert Consensus Recommendations for the Suspicion and Diagnosis of Transthyretin Cardiac Amyloidosis

ABSTRACT: Cardiomyopathy is a manifestation of transthyretin amyloidosis (ATTR), which is an underrecognized systemic disease whereby the transthyretin protein misfolds to form fibrils that deposit in various tissues and organs. ATTR amyloidosis is debilitating and associated with poor life expectancy, especially in those with cardiac dysfunction, but a variety of treatment options have recently become available. Considered a rare disease, ATTR amyloidosis may be more prevalent than thought, particularly in older persons. Diagnosis is often delayed because of a lack of disease awareness and the heterogeneity of symptoms at presentation. Given the recent availability of effective treatments, early recognition and diagnosis are especially critical because treatment is likely more effective earlier in the disease course. The Amyloidosis Research Consortium recently convened a group of experts in ATTR amyloidosis who, through an iterative process, agreed on best practices for suspicion, diagnosis, and characterization of disease. This review describes these consensus recommendations for ATTR associated with cardiomyopathy as a resource to aid cardiologists and others in the recognition and diagnosis of ATTR associated with cardiomyopathy. Included in this review is an overview of red flag signs and symptoms and a recommended diagnostic approach, including testing for monoclonal protein, scintigraphy, or biopsy and, if ATTR associated with cardiomyopathy is identified, TTR genotyping.

Mathew S. Maurer, MD Sabahat Bokhari, MD Thibaud Damy, MD, PhD Sharmila Dorbala, MD Brian M. Drachman, MD Marianna Fontana, PhD Martha Grogan, MD Arnt V. Kristen, MD Isabelle Lousada, MA Jose Nativi-Nicolau, MD Candida Cristina Quarta, MD, PhD Claudio Rapezzi, MD Frederick L. Ruberg, MD **Ronald Witteles, MD** Giampaolo Merlini, MD

Key Words: amyloid acardiomyopathies a diagnosis heart failure arare diseases

© 2019 American Heart Association, Inc.

https://www.ahajournals.org/journal/ circheartfailure

ransthyretin amyloidosis (ATTR) is a disease caused by abnormal fibrils derived from TTR (transthyretin), a protein produced mainly by the liver, which aggregate and deposit in tissues and organs.¹ Cardiomyopathy is a common manifestation of ATTR amyloidosis (ATTR associated with cardiomyopathy [ATTR-CM]) and is associated with a particularly poor life expectancy of 2 to 6 years after diagnosis.² Patients with ATTR-CM experience debilitating physical symptoms common to heart failure (HF), such as exercise intolerance and fatique, which result in decreased functional capacity, diminished guality of life, and eventual death.³ ATTR-CM can be acquired through aggregation of wild-type TTR (ATTRwt) or inherited from a variety of genetic variants of TTR (mutant transthyretin amyloidosis [ATTRm]; also known as hereditary ATTR).

ATTRm is considered rare and is transmitted in an autosomal-dominant manner and with variable penetrance. Certain variants typically result in cardiomyopathy, whereas others typically result in polyneuropathy, although cardiomyopathy and polyneuropathy manifestations may overlap (Figure 1). The prevalence of cardiomyopathy among persons with ATTRm is estimated at \approx 40000 of the 50000 persons with ATTRm globally,⁴ but this may be an underestimate.

The most common worldwide *TTR* variant, Val122lle (or pV142l), occurs in \approx 3% to 4% of black Americans, with undefined phenotypic penetrance.^{5,6} This Val122lle *TTR* variant manifests predominantly as cardiomyopathy,⁷ and 1 estimate shows 10% of black Americans with HF who are older than 60 are carriers of the Val122lle *TTR* variant.⁸ Thr60Ala, another common *TTR* variant, often manifests as a mixed phenotype, including cardiomyopathy, polyneuropathy, and gastrointestinal dysfunction and is present in \approx 1% of persons in northwest Ireland.⁹ The Val30Met variant is the most common cause of ATTRm with polyneuropathy; however, late-onset ATTRm in patients of the Val30Met variant typically manifests as cardiomyopathy. Phenotypic penetrance of ATTRm is clearly age dependent; thus, ascertainment of population prevalence varies depending on age.

The true prevalence of ATTRwt is unknown; it may be relatively high compared with the prevalence of ATTRm. In autopsy studies, ≈25% of the hearts of persons 80 years or older contained wild-type TTR fibrils, regardless of the presence of symptoms.^{4,10} Studies using nonbiopsy approaches to diagnosis demonstrate a TTR prevalence of 16% among patients undergoing percutaneous aortic valve replacement for severe aortic stenosis,¹¹ 13% among patients with heart failure with a preserved ejection fraction,¹² 5% among patients with presumed hypertrophic cardiomyopathy,¹³ and 7% to 8% among patients with carpal tunnel syndrome on biopsy of the tenosynovial tissue.¹⁴ Furthermore, ≈1% to 3% of persons older than 75 showed myocardial retention of the diphosphono-1,2-propanodicarboxylic acid, which is indicative of TTR cardiac amyloidosis.^{15,16}

Delays in diagnosis of ATTR-CM amyloidosis commonly occur because of physician- and disease-related reasons, including fragmented knowledge among different specialists and subspecialists, shortage of centers and specialists dedicated to disease management, erroneous belief that it is an incurable disease, perceived rarity of the condition, intrinsic phenotypic and genotypic heterogeneity, and, in some cases, the necessity of target organ tissue histological diagnosis.^{12,17,18}

The Amyloidosis Research Consortium recently led the development of a comprehensive set of consensus recommendations for the suspicion and diagnosis of ATTR amyloidosis. These recommendations were developed in collaboration with companies conducting research in ATTR amyloidosis (GSK, Ionis, Pfizer, and Alnylam) and through an iterative process with key specialists in amyloidosis. They also reflect collaboration and consensus among key amyloidosis experts of best practices for diagnosis and characterization of the disease.

This review describes the consensus recommendations for ATTR-CM amyloidosis with a goal of providing clinicians with an overview of key aspects of ATTR-CM

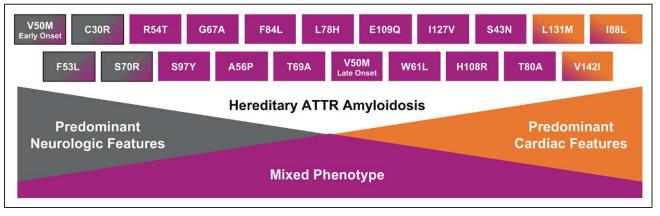

Figure 1. Genotype–phenotype correlations in mutant transthyretin amyloidosis. ATTR, transthyretin amyloidosis. Reprinted with permission from Akcea Therapeutics.

diagnosis to help facilitate rapid and accurate identification of the disease. Focus is placed on disease presentation, characterization, and challenges for early and accurate diagnosis.

MISDIAGNOSIS AND RAISING SUSPICION

Misdiagnosis

Because they are considered rare and typically manifest with heterogeneous symptoms similar to those of other more common diseases, ATTRm and ATTRwt amyloidosis can be difficult to diagnose. Unexplained sensorimotor neuropathy or autonomic symptoms, such as orthostasis, erectile dysfunction, sweating abnormalities, and diarrhea, may lead to many lengthy and unfocused medical evaluations before amyloid is discovered. Depending on the mutation, patients with ATTR-CM show common signs and symptoms of HF, such as dyspnea, orthopnea, paroxysmal nocturnal dyspnea, edema, fatigue, exercise intolerance, dizziness/syncope, palpitations, electrical conduction abnormalities, and arrhythmias. Therefore, ATTR-CM is sometimes mistakenly diagnosed as hypertrophic cardiomyopathy¹³ or as generic, undifferentiated heart failure with preserved ejection fraction rather than as amyloidosis.¹²

It is significant that in addition to symptoms of cardiomyopathy, other systemic phenotypes such as polyneuropathy and gastrointestinal disorders may be present. Because of the age-dependent development of ATTR-CM, many patients have true comorbid conditions including hypertension, diabetes mellitus, ischemic heart disease, or aortic stenosis (particularly low flow-low gradient) before amyloidosis develops. In this context, a high degree of clinical suspicion is necessary to identify incident ATTR-CM.

Signs and Symptoms

The spectrum of clinical presentations in patients with ATTR amyloidosis obliges all clinicians to be aware of common disease patterns (Table 1; Figure 2), additional clues, and commonly affected populations. Suspicion of ATTR-CM should be triggered in older persons who have been hospitalized for HF, elevated troponin levels, or levels of NT-proBNP (N-terminal pro-brain natriuretic peptide) that are out of proportion to the clinical context. Other hints of ATTR amyloidosis include hypertension that resolves over time and an intolerance of ACE (angiotensin-converting enzyme) inhibitors, angiotensin receptor blockers, or β blockers. In addition, though not infrequent in the general population, carpal tunnel syndrome occurs particularly frequently among males with ATTR.¹⁹ Lumbar spinal stenosis,^{20,21} previous orthopedic procedures,²² and

Table 1. Diagnostic Clues to ATTR-CM

History/examination clues
Evidence of right-sided heart failure (eg, hepatomegaly, ascites, and lower extremity edema)
HFpEF, particularly in men
Intolerance to ACE inhibitors or beta blockers
Bilateral carpal tunnel syndrome
Lumbar spinal stenosis
Biceps tendon rupture
Unexplained peripheral neuropathy (eg, loss of warm/cold discrimination), particularly if associated with autonomic dysfunction (eg, postural hypotension, alternating bowel pattern)
Unexplained atrial arrhythmias or conduction system disease/need for a pacemaker
Imaging clues
Myocardial uptake on PYP/DPD or HMDP imaging
Infiltrative phenotype (eg, biventricular hypertrophy pericardial effusion, valve thickening, interatrial septal thickening)
Diffuse subendocardial or transmural LGE or increased ECV fraction on cardiac MRI
Apical sparing on longitudinal strain imaging
Low myocardial contraction fraction
Restrictive LV filling with RV wall thickening
Combined clues
HF with unexplained increased LV wall thickening and nondilated LV
Concentric LV wall thickening, possibly with an abnormal QRS voltage- to-LV thickness ratio
Depressed longitudinal LV function despite normal EF
Aortic stenosis with RV thickening, particularly if paradoxical low flow/ low gradient

The sensitivity and specificity of these clues has not been delineated in population-based samples with heart failure. ACE indicates angiotensinconverting enzyme; ATTR-CM, transthyretin amyloidosis with predominant cardiomyopathy; DPD, diphosphono-1,2-propanodicarboxylic acid; ECV, extracellular volume; EF, ejection fraction; HF, heart failure; HFpEF, heart failure with preserved ejection fraction; HMDP, hydroxymethylene diphosphonate; LGE, late gadolinium enhancement; LV, left ventricular; MRI, magnetic resonance imaging; PYP, pyrophosphate; and RV, right ventricular.

spontaneous biceps tendon rupture²³ may also be early indicators of ATTR-CM.

Biomarkers

No plasma or urinary biomarker is available for the diagnosis of ATTR. Nevertheless, in the clinical arena, the combination of very high plasma levels of NT-proBNP (disproportionate compared with the degree of HF) and elevated troponin levels in a patient with echocardiographic hypertrophic phenotype is strongly suggestive of amyloidotic cardiomyopathy and can prompt the diagnostic workup. NT-proBNP is a biomarker that is elevated early in ATTRm amyloidosis before cardiac symptoms appear, especially among asymptomatic carriers of a *TTR* gene mutation or patients with neurological symptoms only.²⁴ In addition, the usefulness of

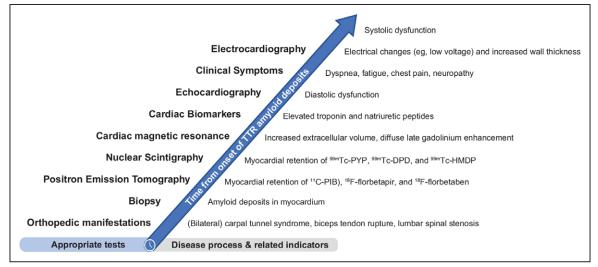

Figure 2. Proposed timeline of appropriate diagnostic tests based on typical disease process.

¹¹C-PIB indicates Pittsburgh compound B; ^{99m}Tc-DPD, ^{99m}tcchnetium-3,3-diphosphono-1,2-propanodicarboxylic acid; ^{99m}Tc-HMDP, hydroxymethylene diphosphonate; ^{99m}Tc-PYP, technetium pyrophosphate; ATTR-CM, transthyretin amyloidosis with predominant cardiomyopathy (either wild-type or hereditary); CA, cardiac amyloidosis; ECG, electrocardiography; LVST, left ventricular septal thickness; and TTR, transthyretin.

circulating retinol binding protein 4 in conjunction with electrocardiographic and echocardiographic measures to identify patients with HF who have ATTR cardiac amyloidosis from the Val122lle mutation has recently been reported.²⁵

Electrocardiography and Cardiac Imaging

Electrocardiography is a broadly available screening test, and findings may reveal abnormalities associated with ATTR-CM (eq, low voltage) that are classically described in patients with cardiac amyloidosis.26-28 However, low voltage is less common in cardiac amyloidosis than a pseudoinfarct pattern of Q waves unrelated to prior myocardial infarctions.²⁷ Given that low QRS voltage has been seen in ≈50% of patients with AL amyloidosis and in ≈25% of patients with ATTR amyloidosis, its usefulness as a screening test is limited by low sensitivity.27 More commonly, cardiac amyloidosis is hallmarked by QRS voltages that are disproportionate to the thickness of the left ventricular (LV) wall, which can be assessed using a ratio of QRS voltage to LV wall thickness.^{29,30} The presence of left ventricular hypertrophy on electrocardiography does not exclude ATTR-CM.

Echocardiography is cost-effective, commonly available, relatively quick to perform, and better than most other imaging techniques at identifying diastolic dysfunction. Although all are not invariably present, classic echocardiography findings of infiltrative disease include LV wall thickening, small LV cavity size, biatrial enlargement, thickened valves, elevated right ventricular systolic pressure and atrial septum thickness, granular sparkling appearance of the myocardial wall, pericardial effusion, restrictive transmitral Doppler filling pattern, and reduced ventricular strain, apical-to-basal strain ratio >2.1, LV ejection fraction-to-strain ratio >4 (Figures 2 and 3).^{26,31,32} Combining electrocardiography (low voltage) and echocardiography (LV septal thickness above the upper limit of normal, especially >12 mm) is particularly useful for increased clinical suspicion of ATTR-CM³³ (Table 1; Figure 2).

Similarly, cardiac magnetic resonance (CMR) can show detailed information about systolic function and cardiac structure (Figure 3). The advantage of CMR is its unique ability to enable tissue characterization,^{34,35} allowing it to differentiate amyloidosis from nonamyloid wall-thickening disorders. On tissue characterization, the typical CMR findings of cardiac amyloidosis include diffuse subendocardial or transmural late gadolinium enhancement on late gadolinium imaging with nulling of the blood pool and elevated native T1 and extracellular volume on T1 mapping sequences. T1 mapping, a relatively new and quantitative CMR technique, with native T1 and extracellular volume, has the potential to longitudinally monitor disease progression.^{35,36}

Myocardial scintigraphy with bone avid tracers ^{99m}technetium pyrophosphate (^{99m}Tc-pyrophosphate), ^{99m}technetium 3,3-diphosphono-1,2-propanodicarboxylic acid (^{99m}Tc-diphosphono-1,2-propanodicarboxylic acid), and ^{99m}technetium hydroxymethylene diphosphonate (^{99m}Tc-hydroxymethylene diphosphonate) has high sensitivity and specificity for ATTR-CM and may help with the early diagnosis of ATTR-CM (Figures 4 and 5).^{37–43} Ease of access, simplicity of imaging, relatively low cost, and specificity for cardiac ATTR amyloid deposits are some of the advantages of myocardial scintigraphy compared with echocardiography, CMR,

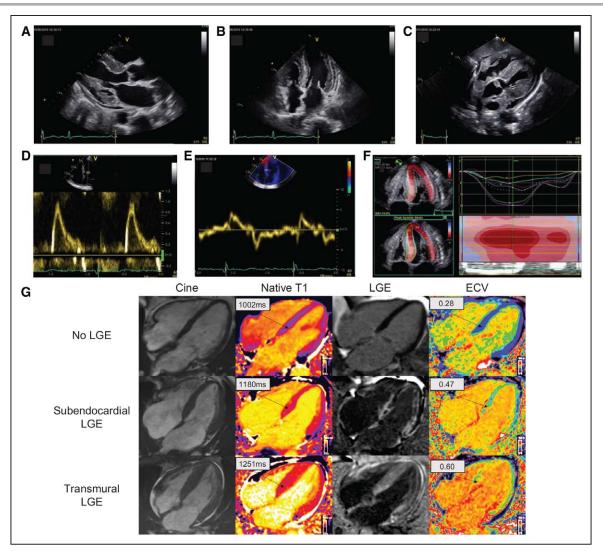

Figure 3. Typical echocardiography and cardiac magnetic resonance (CMR) findings in a patient with cardiac amyloidosis. Parasternal longitudinal axis (A) and apical 4-chamber (B) echocardiography views show considerably increased left ventricular wall thickness in the absence of ventricular dilation; the myocardial walls seem hyperechogenic. Other characteristic findings include biatrial enlargement and thickening of valve leaflets (A and B) of the interatrial septum (B) and right ventricle-free wall (C). A generalized small pericardial effusion is also noticeable (A–C). The profile of left ventricle (LV) filling (D) is restrictive, with markedly elevated E wave, reduced A wave, and decreased deceleration time. A decreased E' wave measurement can be observed on lateral wall tissue Doppler imaging (E). The longitudinal systolic function is impaired with decreased S' measurement on lateral wall tissue Doppler imaging (E) and markedly reduced longitudinal strain evident on the apical 4-chamber view (F). LV longitudinal strain (F) is preserved at the LV apex but is significantly impaired at the midbasal segments. Each colored curve shows longitudinal strain at 1 of the 6 LV measured segments. Dotted line is the mean. Color map represents the 6 LV segments, with time corresponding to the x axis. The bullseve appearance (with apex at the center of the color-coding map) is typical of cardiac amyloidosis. Cardiac magnetic resonance (ECV) maps in a patient with no cardiac amyloidosis (upper row) and 2 patients with cardiac amyloidosis (middle row and bottom row). In the upper row, the patient with no cardiac amyloidosis has no LGE and normal native T1 and ECV maps; in the middle row, the patient with cardiac amyloidosis has a high cardiac amyloid

and endomyocardial biopsy. In addition, the utility of these agents in identifying ATTR-CM before increases in wall thickness are observed or electrocardiographic voltage is reduced^{15,41,44,45} suggests that they may be useful for early identification of affected individuals. Molecular imaging with targeted amyloid-binding positron emission tomography radiotracers ¹¹C-Pittsburgh compound B (¹¹C-PIB),¹⁸F-florbetapir, and 18F-florbetaben is an emerging quantitative diagnostic approach that may distinguish cardiac amyloidosis from other forms of heart disease.^{46–49}

DIAGNOSIS AND ASSESSMENT

A diagnostic approach for patients with suspected cardiac amyloidosis should include testing for monoclonal protein followed by scintigraphy or biopsy (Figure 6).⁵⁰ Clinicians should note that up to 40% of patients with ATTR-CA can have a monoclonal gammopathy of unknown significance⁵¹ and in this setting scintigraphy alone cannot ensure a diagnosis with 100% specificity. Nuclear imaging can also be performed concurrent to AL assessment, even in the case of a detected

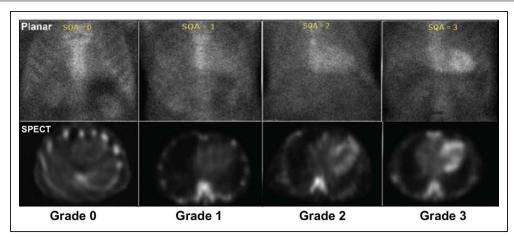

Figure 4. ^{99m}Technetium imaging procedures for cardiac amyloidosis.

SPECT imaging to identify myocardial retention of technetium-based isotopes is particularly useful in discriminating blood pool on planar scans that result in in a false-positive test from myocardial uptake of the isotope indicative of transthyretin amyloidosis with cardiomyopathy. ^{99m}Technetium-pyrophosphate imaging for transthyretin cardiac amyloidosis. Adapted with permission of the American Society of Nuclear Cardiology. ©2018, American Society of Nuclear Cardiology.

monoclonal gammopathy, for additive information. However, in the context of monoclonal gammopathy of unknown significance, endomyocardial biopsy is necessary to definitively diagnose ATTR-CM. If no monoclonal protein is detected and a diagnosis of AL cardiac amyloidosis is excluded, radionuclide scintigraphy alone, without myocardial biopsy, can be used to diagnose ATTR-CM.³⁷ Among all radiotracers that have been tested, diphosphono-1,2-propanodicarboxylic acid, pyrophosphate, and hydroxymethylene diphosphonate are recommended for the diagnosis of amyloidosis (Table 2).^{52,53} The radiotracer ¹²³I-metaiodobenzylguanidine can detect sympathetic innervation of the heart and may indicate cardiac amyloid,^{63–66} although ¹²³I-metaiodobenzylguanidine imaging is also abnormal in other cardiac conditions and is not specific enough to diagnose ATTR-CM. If ATTR-CM is identified, TTR genotyping should be performed.

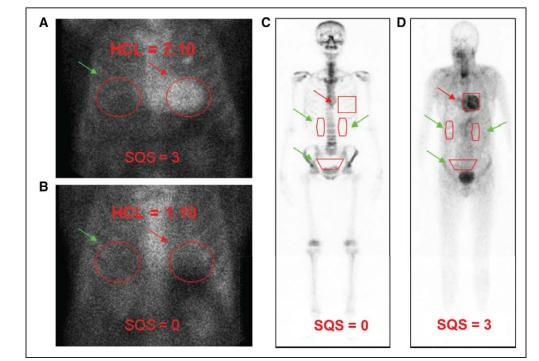

Figure 5. Semiquantitative approach to ^{99m}Tc-PYP/DPD/HMDP imaging in cardiac amyloidosis.

Semiquantitative methods to generate heart-to-contralateral (HCL) ratios with a target region of interest (ROI) over the heart (**A**, **B**, red arrows) mirrored over the contralateral chest for a background ROI (**A**, **B**, green arrows). An HCL ratio of >1.5 on 1-h imaging is diagnostic of transthyretin amyloidosis with predominant cardiomyopathy (ATTR-CM). Comparatively, ^{99m}Tc DPD includes a whole-body scan, 25 to 30 mCi of radiotracer, 200 min of study time, with heart-to-whole-body ratios generated by a target ROI over the heart (**C**, **D**, red arrows) as well as background ROIs over the kidneys and bladder (**C**, **D**, green arrows). **C** and **D**, Adapted from Perugini et al³⁹ with permission. Copyright ©2005, Journal of the American College of Cardiology.^{99m}Tc hydroxymethylene diphosphonate was validated for diagnosing ATTR CA, and representative scans show diffuse myocardial uptake in a patient with cardiac transthyretin amyloidosis at baseline. ^{99m}Tc-DPD indicates ^{99m}Tc-hydroxymethylene diphosphono-1,2-propanodicarboxylic acid; ^{99m}Tc-HMDP, hydroxymethylene diphosphonate; ^{99m}Tc-PYP, technetium pyrophosphate.

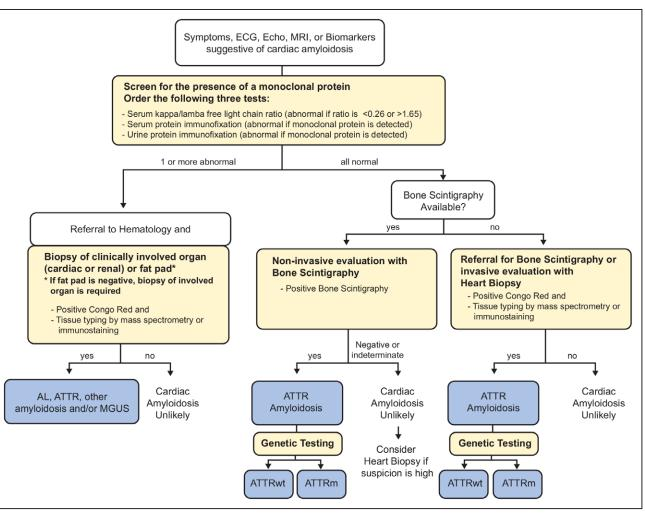

Figure 6. Diagnostic algorithm for patients with suspected cardiac amyloidosis.

Note that urine protein electrophoresis with immunofixation can be performed on spot or 24-h urine collection. AL indicates light chain amyloidosis; ATTR, transthyretin amyloidosis; ATTRm, mutant transthyretin amyloidosis; ATTRwt, wild-type transthyretin amyloidosis; ECG, electrocardiography; Echo, echocardiogram; MGUS, monoclonal gammopathy of undetermined significance; MRI, magnetic resonance imaging. Adapted from Nativi-Nicolau and Maurer⁵⁰ with permission. Copyright ©2018, Wolters Kluwer Health, Inc.

If monoclonal protein is detected, assessments should include amyloid typing of a tissue biopsy from a clinically affected organ (eg, endomyocardial biopsy if the heart is clinically affected), abdominal fat, or bone marrow, depending on availability and expertise at the clinic. TTR genotyping should be performed if a diagnosis of ATTR amyloidosis is made on biopsy. Endomyocardial biopsy is invasive, carries a small risk for serious complications, and requires technical expertise, whereas fat pad biopsy is less invasive and poses little risk but has varying sensitivity in ATTR-CM (with roughly 45% sensitivity for ATTRm and roughly 15% sensitivity for ATTRwt).⁶⁷ Given the high false-negative rate from biopsies of nonclinically involved sites (eg, fat pad, bone marrow), further evaluation is warranted even in the presence of a negative biopsy from such sites if clinical suspicion remains elevated. In such cases, biopsy of a clinically affected organ (eg, endomyocardial biopsy) is imperative. Endomyocardial biopsy assessment with Congo red staining has ≈100% specificity and sensitivity for detecting amyloid deposits and is still considered the gold standard in situations with equivocal noninvasive findings.⁶⁸ Regardless of the site of biopsy, amyloid deposits must then undergo either immunofluorescence or mass spectrometry to confirm the amyloidosis subtype (eg, AL or ATTR).

In patients with confirmed ATTR amyloidosis, TTR gene sequencing is necessary even if they do not have a family history of amyloidosis or evidence of polyneuropathy because the penetrance of ATTRm varies among the variants and families. If a TTR variant is detected, genetic counseling for relatives of the affected patient is indicated.

Prognostic Stratification Using Biomarkers

Natriuretic peptides and cardiac troponins, though not specific markers of ATTR-CM, are well established to assess risk (eg, Mayo staging) and to evaluate response to treatment in patients with AL amyloidosis.^{69–71} However, evidence in AL amyloidosis may not apply to ATTR

Table 2.	Radiotracers for Imaging of Cardiac Amyloidosis
----------	-------------------------------------------------

Radiotracer	Imaging Modality	Mechanism of Uptake	Amyloid Subtype Uptake	Imaging Capability	Considerations
Bone avid tracers prima	arily used in the Uni	ted States			
99mTc-PYP44,54-57	Planar/SPECT	Bone tracer	ATTR-CM	Diagnostic; possibly early detection	Some uptake in patients with AL amyloidosis, less than ATTR amyloidosis
Bone avid tracers prima	arily used outside th	e United States			
^{99m} Tc-DPD ³⁹⁻⁴¹ and ^{99m} Tc-HMDP ^{38,58,59}	Planar/SPECT	Bone tracer	ATTR-CM	Diagnostic; possibly early detection and disease monitoring	Some uptake in patients with AL amyloidosis, less than ATTR amyloidosis
Amyloid-binding radio	tracers				
¹¹ C-PIB ^{47,60,61}	PET	Amyloid deposits	ATTR-CM, AL amyloidosis	Possibly quantitation of amyloid burden, disease monitoring	Short half-life, expensive isotope relative to SPECT tracers
¹⁸ F-florbetapir ^{48,62}	PET	Amyloid deposits	ATTR-CM, AL amyloidosis	Possibly early detection, quantitation, and disease monitoring	Expensive isotope relative to SPECT tracers
¹⁸ F-florbetaben ⁴⁹	PET	Amyloid deposits	ATTR-CM, AL amyloidosis	Possibly early detection, quantitation, and disease monitoring	Expensive isotope relative to SPECT tracers
¹⁸ F-NaF ^{52,53}	PET	Bone tracer	Equivocal ATTR-CM	Possibly early detection, quantitation, and disease monitoring	No uptake in patients with AL amyloidosis, equivocal uptake in patients with ATTR-CM

The tracers ^{99m}Tc-MDP and ^{99m}Tc-aprotinin are not recommended. ¹¹C-PIB indicates Pittsburgh compound B; ¹⁸F-NaF, sodium fluoride; ^{99m}Tc-DPD, ^{99m}Tc-HMDP, hydroxymethylene diphosphonate; ^{99m}Tc-PYP, technetium pyrophosphate; ¹²³I, iodine-123; AL, amyloid light chain; ATTR-CM, transthyretin amyloidosis with predominant cardiomyopathy (either wild-type or hereditary); PET, positron emission tomography; and SPECT, single-photon emission computed tomography.

amyloidosis because the 2 diseases have substantially different biologies.^{29,72,73} Different staging systems for ATTRwt amyloidosis and ATTR-CM have been proposed. A proposed system in patients with ATTRwt includes NT-proBNP (>3000 pg/mL) and troponin T (>0.05 ng/mL).⁷⁴ The most recently proposed system for staging ATTR-CM (including ATTRwt and ATTRm) uses NT-proBNP (>3000 pg/mL) and estimated glomerular filtration rate (<45 mL/ minute).⁷⁵ Staging in both systems is defined such that stage 1 does not meet either threshold, stage 2 meets 1 of the 2 thresholds, and stage 3 meets both thresholds.

FUTURE DIRECTIONS

To reduce the delays in diagnosis of this important health problem, specific programs for screening or early identification should be studied that leverage techniques having appropriate sensitivity and specificity as well as favorable cost/benefit. Implementation of appropriate screening programs for ATTR-CM will need to include factors such as whether there are methods and facilities available for diagnosis, whether certain diagnostic tests are acceptable to those at risk, and the particular test characteristics, as well as cost and benefits of treatments and when appropriate timing would be for the intervention. Given that prognosis is highly dependent on the underlying cardiac dysfunction coupled with the recently available treatments for ATTR amyloidosis, screening programs may become important.

CONCLUSIONS

ATTR amyloidosis is a progressive disease associated with increased morbidity and mortality and occurs in inherited (ATTRm or hereditary ATTR) or acquired (ATTRwt) forms. Disease-related cardiac dysfunction in patients with ATTR amyloidosis is associated with particularly poor outcomes and is a manifestation of many of the genetic variants and the wild-type form of ATTR amyloidosis.

Diagnosis of ATTR-CM is often missed or mistaken as hypertrophic cardiomyopathy or heart failure with preserved ejection fraction of unknown cause. Although considered a rare disease, the true prevalence of ATTR-CM is unclear and is likely higher than appreciated. Physicians should consider systemic signs and symptoms along with evidence from biomarkers and imaging to build suspicion for ATTR-CM. To facilitate early diagnosis of ATTR-CM, evaluation of myocardial uptake on bone scintigraphy should be considered in patients with HF, unexplained neuropathy, family history of amyloidosis, or unexplained increased LV wall thickness. Appropriate evidence on echocardiography or cardiac MRI—combined with no light chain clone, grade ≥ 2 myocardial uptake of ^{99m}Tc-pyrophosphate, diphosphono-1,2-propanodicarboxylic acid, and hydroxymethylene diphosphonate-is diagnostic of ATTR-CM, in which case endomyocardial biopsy is unnecessary. Genetic testing should be performed to differentiate ATTRm from ATTRwt causes of ATTR-CM.

The consensus recommendations described in this review were developed with the goal of providing clinicians with an overview of key aspects of ATTR-CM diagnosis. We hope these recommendations facilitate early, rapid, and accurate identification of ATTR-CM to allow implementation of targeted, disease-modifying treatment and improved outcomes for patients.

ARTICLE INFORMATION

Correspondence

Mathew S. Maurer, MD, Columbia University Medical Center, 622 W 168th St, New York, NY 10032. Email msm10@cumc.columbia.edu

Affiliations

Division of Cardiology, Department of Medicine, Columbia University Medical Center, New York (M.S.M., S.B.). Department of Cardiology, Center for Cardiac Amyloidosis, GRC Amyloid Research Institute, DHU A-TVB, APHP CHU Henri Mondor and Université Paris Est Créteil, France (T.D.). Division of Nuclear Medicine and Molecular Imaging, Department of Radiology, Brigham and Women's Hospital, Boston, MA (S.D.). Department of Cardiovascular Medicine, University of Pennsylvania Perelman School of Medicine, Philadelphia (B.M.D.). National Amyloidosis Centre, Division of Medicine, University College London, United Kingdom (M.F., C.C.Q.). Cardiovascular Medicine, Mayo Clinic, Rochester, MN (M.G.). Department of Cardiology, Amyloidosis Center, University of Heidelberg, Germany (A.V.K.). Amyloidosis Research Consortium, Newton, MA (I.L.). Division of Cardiovascular Medicine, University of Utah Health, Salt Lake City (J.N.-N.). Department of Experimental, Diagnostic and Specialty Medicine, Alma Mater Studiorum University of Bologna, Italy (C.C.Q., C.R.). Cardiovascular Center, Boston University School of Medicine, Boston Medical Center, MA (F.L.R.). Stanford Amyloid Center, Division of Cardiovascular Medicine, Stanford University School of Medicine, CA (R.W.). Amyloidosis Center Foundation IRCCS Policlinico San Matteo, Italy (G.M.). Department of Molecular Medicine, University of Pavia, Italy (G.M.).

Acknowledgments

Funding support for these recommendations was received from GSK, lonis, Pfizer, and Alnylam; these companies were not involved in writing this manuscript. Medical writing and editorial assistance was provided by ApotheCom (San Francisco, CA).

Sources of Funding

This review was sponsored by the Amyloidosis Research Consortium.

Disclosures

Dr Maurer served on the steering committee of the Tafamidis in Transthyretin Cardiomyopathy Clinical Trial. His institution received research support for clinical studies from Pfizer and Alnylam. He has served on advisory boards or Data and Safety Monitoring Boards for Akcea, Ionis, Prothena, Pfizer, Alnylam, Eidos, GSK. Dr Bokhari receives honoraria from Pfizer. Dr Damy's institution received research support for clinical studies from Pfizer and Alnylam. He has served on advisory boards or DSMBs for Akcea, Ionis, Prothena, Pfizer, Alnylam, and GSK. Dr Dorbala received consulting fees from Pfizer, GEHC, and Advanced Accelerator Applications. Dr Drachman received consulting fees from Pfizer and Alnylam (not significant). Dr Fontana received research grants from GSK, salary from BHF FS/18/21/33447, and honoraria from Pfizer, Alnylam, and Prothena (modest). Dr Grogan received research funding from Alnylam, Eidos, Pfizer, and Prothena. Dr Kristen received consulting fees from Akcea EIDOS and honoraria/travel support from Pfizer, Akcea, and Alnylam. I. Lousada received an honorarium from Akcea. Dr Nativi-Nicolau received research funding for clinical studies from Pfizer, Akcea, and Eidos and served on advisory boards for Alnylam, Ionis, Akcea, and Pfizer. Dr Quarta received honoraria from Alnylam. Dr Rapezzi received research grants from Pfizer and honoraria from Pfizer and Alnylam. Dr Ruberg received consulting fees from Pfizer and GSK and grant support from Eidos (significant). Dr Witteles received advisory board honoraria from Pfizer, Alnylam, and Eidos and clinical trial research support from Pfizer and Eidos. Dr Merlini received honoraria from Janssen, honoraria and travel support from Prothena,

travel support from Celgene, and consulting fees from Millennium, Pfizer, Janssen, Prothena, and Ionis.

REFERENCES

- Castaño A, Drachman BM, Judge D, Maurer MS. Natural history and therapy of TTR-cardiac amyloidosis: emerging disease-modifying therapies from organ transplantation to stabilizer and silencer drugs. *Heart Fail Rev.* 2015;20:163–178. doi: 10.1007/s10741-014-9462-7
- Patel KS, Hawkins PN. Cardiac amyloidosis: where are we today? J Intern Med. 2015;278:126–144. doi: 10.1111/joim.12383
- Brunjes DL, Castano A, Clemons A, Rubin J, Maurer MS. Transthyretin cardiac amyloidosis in older Americans. J Card Fail. 2016;22:996–1003. doi: 10.1016/j.cardfail.2016.10.008
- Hawkins PN, Ando Y, Dispenzeri A, Gonzalez-Duarte A, Adams D, Suhr OB. Evolving landscape in the management of transthyretin amyloidosis. *Ann Med.* 2015;47:625–638. doi: 10.3109/07853890.2015.1068949
- Jacobson DR, Pastore R, Pool S, Malendowicz S, Kane I, Shivji A, Embury SH, Ballas SK, Buxbaum JN. Revised transthyretin lle 122 allele frequency in African-Americans. *Hum Genet*. 1996;98:236–238. doi: 10.1007/s004390050199
- Quarta CC, Buxbaum JN, Shah AM, Falk RH, Claggett B, Kitzman DW, Mosley TH, Butler KR, Boerwinkle E, Solomon SD. The amyloidogenic V122I transthyretin variant in elderly black Americans. *N Engl J Med.* 2015;372:21–29. doi: 10.1056/NEJMoa1404852
- Jacobson DR, Pastore RD, Yaghoubian R, Kane I, Gallo G, Buck FS, Buxbaum JN. Variant-sequence transthyretin (isoleucine 122) in late-onset cardiac amyloidosis in black Americans. N Engl J Med. 1997;336:466– 473. doi: 10.1056/NEJM199702133360703
- Buxbaum J, Jacobson DR, Tagoe C, Alexander A, Kitzman DW, Greenberg B, Thaneemit-Chen S, Lavori P. Transthyretin V122I in African Americans with congestive heart failure. *J Am Coll Cardiol.* 2006;47:1724–1725. doi: 10.1016/j.jacc.2006.01.042
- Reilly MM, Staunton H, Harding AE. Familial amyloid polyneuropathy (TTR ala 60) in north west Ireland: a clinical, genetic, and epidemiological study. *J Neurol Neurosurg Psychiatry.* 1995;59:45–49. doi: 10.1136/jnnp.59.1.45
- Tanskanen M, Peuralinna T, Polvikoski T, Notkola IL, Sulkava R, Hardy J, Singleton A, Kiuru-Enari S, Paetau A, Tienari PJ, Myllykangas L. Senile systemic amyloidosis affects 25% of the very aged and associates with genetic variation in alpha2-macroglobulin and tau: a population-based autopsy study. Ann Med. 2008;40:232–239. doi: 10.1080/07853890701842988
- Castaño A, Narotsky DL, Hamid N, Khalique OK, Morgenstern R, DeLuca A, Rubin J, Chiuzan C, Nazif T, Vahl T, George I, Kodali S, Leon MB, Hahn R, Bokhari S, Maurer MS. Unveiling transthyretin cardiac amyloidosis and its predictors among elderly patients with severe aortic stenosis undergoing transcatheter aortic valve replacement. *Eur Heart J.* 2017;38:2879–2887. doi: 10.1093/eurheartj/ehx350
- González-López E, Gallego-Delgado M, Guzzo-Merello G, de Haro-Del Moral FJ, Cobo-Marcos M, Robles C, Bornstein B, Salas C, Lara-Pezzi E, Alonso-Pulpon L, Garcia-Pavia P. Wild-type transthyretin amyloidosis as a cause of heart failure with preserved ejection fraction. *Eur Heart J.* 2015;36:2585–2594. doi: 10.1093/eurheartj/ehv338
- Damy T, Costes B, Hagège AA, Donal E, Eicher JC, Slama M, Guellich A, Rappeneau S, Gueffet JP, Logeart D, Planté-Bordeneuve V, Bouvaist H, Huttin O, Mulak G, Dubois-Randé JL, Goossens M, Canoui-Poitrine F, Buxbaum JN. Prevalence and clinical phenotype of hereditary transthyretin amyloid cardiomyopathy in patients with increased left ventricular wall thickness. *Eur Heart J.* 2016;37:1826–1834. doi: 10.1093/eurhearti/ehv583
- Sperry BW, Reyes BA, Ikram A, Donnelly JP, Phelan D, Jaber WA, Shapiro D, Evans PJ, Maschke S, Kilpatrick SE, Tan CD, Rodriguez ER, Monteiro C, Tang WHW, Kelly JW, Seitz WH Jr, Hanna M. Tenosynovial and cardiac amyloidosis in patients undergoing carpal tunnel release. J Am Coll Cardiol. 2018;72:2040–2050. doi: 10.1016/j.jacc.2018.07.092
- Longhi S, Guidalotti PL, Quarta CC, Gagliardi C, Milandri A, Lorenzini M, Potena L, Leone O, Bartolomei I, Pastorelli F, Salvi F, Rapezzi C. Identification of TTR-related subclinical amyloidosis with 99mTc-DPD scintigraphy. JACC Cardiovasc Imaging. 2014;7:531–532. doi: 10.1016/j.jcmg.2014.03.004
- Mohamed-Salem L, Santos-Mateo JJ, Sanchez-Serna J, Hernández-Vicente Á, Reyes-Marle R, Castellón Sánchez MI, Claver-Valderas MA, Gonzalez-Vioque E, Haro-Del Moral FJ, García-Pavía P, Pascual-Figal DA. Prevalence of wild type ATTR assessed as myocardial uptake in bone scan in the elderly population. *Int J Cardiol.* 2018;270:192–196. doi: 10.1016/j.ijcard.2018.06.006

- Galant NJ, Westermark P, Higaki JN, Chakrabartty A. Transthyretin amyloidosis: an under-recognized neuropathy and cardiomyopathy. *Clin Sci* (Lond). 2017;131:395–409. doi: 10.1042/CS20160413
- Lousada I, Comenzo RL, Landau H, Guthrie S, Merlini G. Patient experience with hereditary and wild-type transthyretin amyloidosis: a survey from the Amyloidosis Research Consortium. Paper Presented at: First European Congress on Hereditary ATTR Amyloidosis; November 2–3, 2015; Paris, France.
- Sekijima Y, Uchiyama S, Tojo K, Sano K, Shimizu Y, Imaeda T, Hoshii Y, Kato H, Ikeda S. High prevalence of wild-type transthyretin deposition in patients with idiopathic carpal tunnel syndrome: a common cause of carpal tunnel syndrome in the elderly. *Hum Pathol.* 2011;42:1785–1791. doi: 10.1016/j.humpath.2011.03.004
- Yanagisawa A, Ueda M, Sueyoshi T, Okada T, Fujimoto T, Ogi Y, Kitagawa K, Tasaki M, Misumi Y, Oshima T, Jono H, Obayashi K, Hirakawa K, Uchida H, Westermark P, Ando Y, Mizuta H. Amyloid deposits derived from transthyretin in the ligamentum flavum as related to lumbar spinal canal stenosis. *Mod Pathol.* 2015;28:201–207. doi: 10.1038/modpathol.2014.102
- Westermark P, Westermark GT, Suhr OB, Berg S. Transthyretin-derived amyloidosis: probably a common cause of lumbar spinal stenosis. Ups J Med Sci. 2014;119:223–228. doi: 10.3109/03009734.2014.895786
- Rubin J, Alvarez J, Teruya S, Castano A, Lehman RA, Weidenbaum M, Geller JA, Helmke S, Maurer MS. Hip and knee arthroplasty are common among patients with transthyretin cardiac amyloidosis, occurring years before cardiac amyloid diagnosis: can we identify affected patients earlier? *Amyloid*. 2017;24:226–230. doi: 10.1080/13506129.2017.1375908
- Geller HI, Singh A, Alexander KM, Mirto TM, Falk RH. Association between ruptured distal biceps tendon and wild-type transthyretin cardiac amyloidosis. JAMA. 2017;318:962–963. doi: 10.1001/jama.2017.9236
- Damy T, Deux JF, Moutereau S, Guendouz S, Mohty D, Rappeneau S, Guellich A, Hittinger L, Loric S, Lefaucheur JP, Plante-Bordeneuve V. Role of natriuretic peptide to predict cardiac abnormalities in patients with hereditary transthyretin amyloidosis. *Amyloid.* 2013;20:212–220. doi: 10.3109/13506129.2013.825240
- Arvanitis M, Koch CM, Chan GG, Torres-Arancivia C, LaValley MP, Jacobson DR, Berk JL, Connors LH, Ruberg FL. Identification of transthyretin cardiac amyloidosis using serum retinol-binding protein 4 and a clinical prediction model. *JAMA Cardiol.* 2017;2:305–313. doi: 10.1001/jamacardio.2016.5864
- Rapezzi C, Quarta CC, Riva L, Longhi S, Gallelli I, Lorenzini M, Ciliberti P, Biagini E, Salvi F, Branzi A. Transthyretin-related amyloidoses and the heart: a clinical overview. *Nat Rev Cardiol.* 2010;7:398–408. doi: 10.1038/nrcardio.2010.67
- 27. Ruberg FL, Berk JL. Transthyretin (TTR) cardiac amyloidosis. *Circulation*. 2012;126:1286–1300. doi: 10.1161/CIRCULATIONAHA.111.078915
- Quarta CC, Kruger JL, Falk RH. Cardiac amyloidosis. Circulation. 2012;126:e178–e182. doi: 10.1161/CIRCULATIONAHA.111.069195
- Quarta CC, Solomon SD, Uraizee I, Kruger J, Longhi S, Ferlito M, Gagliardi C, Milandri A, Rapezzi C, Falk RH. Left ventricular structure and function in transthyretin-related versus light-chain cardiac amyloidosis. *Circulation*. 2014;129:1840–1849. doi: 10.1161/CIRCULATIONAHA.113.006242
- Carroll JD, Gaasch WH, McAdam KP. Amyloid cardiomyopathy: characterization by a distinctive voltage/mass relation. *Am J Cardiol.* 1982;49:9–13. doi: 10.1016/0002-9149(82)90270-3
- 31. Falk RH. Diagnosis and management of the cardiac amyloidoses. *Circulation*. 2005;112:2047–2060. doi: 10.1161/CIRCULATIONAHA.104.489187
- Maurer MS, Elliott P, Comenzo R, Semigran M, Rapezzi C. Addressing common questions encountered in the diagnosis and management of cardiac amyloidosis. *Circulation*. 2017;135:1357–1377. doi: 10.1161/CIRCULATIONAHA.116.024438
- 33. Di Bella G, Minutoli F, Piaggi P, Casale M, Mazzeo A, Zito C, Oreto G, Baldari S, Vita G, Pingitore A, Khandheria BK, Carerj S. Usefulness of combining electrocardiographic and echocardiographic findings and brain natriuretic peptide in early detection of cardiac amyloidosis in subjects with transthyretin gene mutation. *Am J Cardiol.* 2015;116:1122–1127. doi: 10.1016/j.amjcard.2015.07.008
- Maceira AM, Joshi J, Prasad SK, Moon JC, Perugini E, Harding I, Sheppard MN, Poole-Wilson PA, Hawkins PN, Pennell DJ. Cardiovascular magnetic resonance in cardiac amyloidosis. *Circulation*. 2005;111:186– 193. doi: 10.1161/01.CIR.0000152819.97857.9D
- Martinez-Naharro A, Treibel TA, Abdel-Gadir A, Bulluck H, Zumbo G, Knight DS, Kotecha T, Francis R, Hutt DF, Rezk T, Rosmini S, Quarta CC, Whelan CJ, Kellman P, Gillmore JD, Moon JC, Hawkins PN, Fontana M. Magnetic resonance in transthyretin cardiac amyloidosis. J Am Coll Cardiol. 2017;70:466–477. doi: 10.1016/j.jacc.2017.05.053

- Martinez-Naharro A, Kotecha T, Norrington K, Boldrini M, Rezk T, Quarta C, Treibel TA, Whelan CJ, Knight DS, Kellman P, Ruberg FL, Gillmore JD, Moon JC, Hawkins PN, Fontana M. Native T1 and extracellular volume in transthyretin amyloidosis. *JACC Cardiovasc Imaging*. 2019;12:810–819. doi: 10.1016/j.jcmg.2018.02.006
- 37. Gillmore JD, Maurer MS, Falk RH, Merlini G, Damy T, Dispenzieri A, Wechalekar AD, Berk JL, Quarta CC, Grogan M, Lachmann HJ, Bokhari S, Castano A, Dorbala S, Johnson GB, Glaudemans AW, Rezk T, Fontana M, Palladini G, Milani P, Guidalotti PL, Flatman K, Lane T, Vonberg FW, Whelan CJ, Moon JC, Ruberg FL, Miller EJ, Hutt DF, Hazenberg BP, Rapezzi C, Hawkins PN. Nonbiopsy diagnosis of cardiac transthyretin amyloidosis. *Circulation*. 2016;133:2404–2412. doi: 10.1161/CIRCULATIONAHA. 116.021612
- Galat A, Rosso J, Guellich A, Van Der Gucht A, Rappeneau S, Bodez D, Guendouz S, Tissot CM, Hittinger L, Dubois-Randé JL, Plante-Bordeneuve V, Itti E, Meignan M, Damy T. Usefulness of (99m)Tc-HMDP scintigraphy for the etiologic diagnosis and prognosis of cardiac amyloidosis. *Amyloid.* 2015;22:210–220. doi: 10.3109/13506129.2015.1072089
- Perugini E, Guidalotti PL, Salvi F, Cooke RM, Pettinato C, Riva L, Leone O, Farsad M, Ciliberti P, Bacchi-Reggiani L, Fallani F, Branzi A, Rapezzi C. Noninvasive etiologic diagnosis of cardiac amyloidosis using 99mTc-3,3diphosphono-1,2-propanodicarboxylic acid scintigraphy. J Am Coll Cardiol. 2005;46:1076–1084. doi: 10.1016/j.jacc.2005.05.073
- Rapezzi C, Quarta CC, Guidalotti PL, Longhi S, Pettinato C, Leone O, Ferlini A, Salvi F, Gallo P, Gagliardi C, Branzi A. Usefulness and limitations of 99mTc-3,3-diphosphono-1,2-propanodicarboxylic acid scintigraphy in the aetiological diagnosis of amyloidotic cardiomyopathy. *Eur J Nucl Med Mol Imaging*. 2011;38:470–478. doi: 10.1007/s00259-010-1642-7
- Rapezzi C, Quarta CC, Guidalotti PL, Pettinato C, Fanti S, Leone O, Ferlini A, Longhi S, Lorenzini M, Reggiani LB, Gagliardi C, Gallo P, Villani C, Salvi F. Role of (99m)Tc-DPD scintigraphy in diagnosis and prognosis of hereditary transthyretin-related cardiac amyloidosis. *JACC Cardiovasc Imaging*. 2011;4:659–670. doi: 10.1016/j.jcmg.2011.03.016
- Pilebro B, Suhr OB, Näslund U, Westermark P, Lindqvist P, Sundström T. (99m)Tc-DPD uptake reflects amyloid fibril composition in hereditary transthyretin amyloidosis. *Ups J Med Sci.* 2016;121:17–24. doi: 10.3109/03009734.2015.1122687
- Falk RH, Quarta CC, Dorbala S. How to image cardiac amyloidosis. Circ Cardiovasc Imaging. 2014;7:552–562. doi: 10.1161/CIRCIMAGING. 113.001396
- Haq M, Pawar S, Berk JL, Miller EJ, Ruberg FL. Can 99mTc-pyrophosphate aid in early detection of cardiac involvement in asymptomatic variant TTR amyloidosis? *JACC Cardiovasc Imaging*. 2017;10:713–714. doi: 10.1016/j.jcmg.2016.06.003
- 45. Glaudemans AW, van Rheenen RW, van den Berg MP, Noordzij W, Koole M, Blokzijl H, Dierckx RA, Slart RH, Hazenberg BP. Bone scintigraphy with (99m)technetium-hydroxymethylene diphosphonate allows early diagnosis of cardiac involvement in patients with transthyretin-derived systemic amyloidosis. *Amyloid*. 2014;21:35–44. doi: 10.3109/13506129. 2013.871250
- 46. Park MA, Padera RF, Belanger A, Dubey S, Hwang DH, Veeranna V, Falk RH, Di Carli MF, Dorbala S. 18F-florbetapir binds specifically to myocardial light chain and transthyretin amyloid deposits: autoradiography study. *Circ Cardiovasc Imaging*. 2015;8:e002954. doi: 10.1161/CIRCIMAGING. 114.002954
- Antoni G, Lubberink M, Estrada S, Axelsson J, Carlson K, Lindsjö L, Kero T, Långström B, Granstam SO, Rosengren S, Vedin O, Wassberg C, Wikström G, Westermark P, Sörensen J. In vivo visualization of amyloid deposits in the heart with 11C-PIB and PET. J Nucl Med. 2013;54:213–220. doi: 10.2967/jnumed.111.102053
- Dorbala S, Vangala D, Semer J, Strader C, Bruyere JR Jr, Di Carli MF, Moore SC, Falk RH. Imaging cardiac amyloidosis: a pilot study using ¹⁸Fflorbetapir positron emission tomography. *Eur J Nucl Med Mol Imaging*. 2014;41:1652–1662. doi: 10.1007/s00259-014-2787-6
- Law WP, Wang WY, Moore PT, Mollee PN, Ng AC. Cardiac amyloid imaging with 18F-florbetaben PET: a pilot study. J Nucl Med. 2016;57:1733– 1739. doi: 10.2967/jnumed.115.169870
- Nativi-Nicolau J, Maurer MS. Amyloidosis cardiomyopathy: update in the diagnosis and treatment of the most common types. *Curr Opin Cardiol.* 2018;33:571–579. doi: 10.1097/HCO.00000000000547
- Phull P, Sanchorawala V, Connors LH, Doros G, Ruberg FL, Berk JL, Sarosiek S. Monoclonal gammopathy of undetermined significance in systemic transthyretin amyloidosis (ATTR). *Amyloid*. 2018;25:62–67. doi: 10.1080/13506129.2018.1436048

- Van Der Gucht A, Galat A, Rosso J, Guellich A, Garot J, Bodez D, Plante-Bordeneuve V, Hittinger L, Dubois-Randé JL, Evangelista E, Sasanelli M, Chalaye J, Meignan M, Itti E, Damy T. [18F]-NaF PET/CT imaging in cardiac amyloidosis. J Nucl Cardiol. 2016;23:846–849. doi: 10.1007/s12350-015-0287-0
- Gagliardi C, Tabacchi E, Bonfiglioli R, Diodato S, Nanni C, Guidalotti P, Lorenzini M, Lodi F, Milandri A, Rapezzi C, Fanti S. Does the etiology of cardiac amyloidosis determine the myocardial uptake of [18F]-NaF PET/CT? J Nucl Cardiol. 2017;24:746–749. doi: 10.1007/s12350-016-0457-8
- Bokhari S, Morgenstern R, Weinberg R, Kinkhabwala M, Panagiotou D, Castano A, DeLuca A, Kontak A, Jin Z, Maurer MS. Standardization of 99mTechnetium pyrophosphate imaging methodology to diagnose TTR cardiac amyloidosis. J Nucl Cardiol. 2018;25:181–190. doi: 10.1007/s12350-016-0610-4
- Bokhari S, Castaño A, Pozniakoff T, Deslisle S, Latif F, Maurer MS. (99m)Tc-pyrophosphate scintigraphy for differentiating light-chain cardiac amyloidosis from the transthyretin-related familial and senile cardiac amyloidoses. *Circ Cardiovasc Imaging*. 2013;6:195–201. doi: 10.1161/CIRCIMAGING.112.000132
- Castano A, Haq M, Narotsky DL, Goldsmith J, Weinberg RL, Morgenstern R, Pozniakoff T, Ruberg FL, Miller EJ, Berk JL, Dispenzieri A, Grogan M, Johnson G, Bokhari S, Maurer MS. Multicenter study of planar technetium 99m pyrophosphate cardiac imaging: predicting survival for patients with ATTR cardiac amyloidosis. *JAMA Cardiol.* 2016;1:880–889. doi: 10.1001/jamacardio.2016.2839
- Castaño A, DeLuca A, Weinberg R, Pozniakoff T, Blaner WS, Pirmohamed A, Bettencourt B, Gollob J, Karsten V, Vest JA, Chiuzan C, Maurer MS, Bokhari S. Serial scanning with technetium pyrophosphate (99mTc-PYP) in advanced ATTR cardiac amyloidosis. *J Nucl Cardiol.* 2016;23:1355–1363. doi: 10.1007/s12350-015-0261-x
- Wadhwa SS, Nour R. Tc-99m HDP uptake in cardiac amyloidosis. *Clin Nucl Med.* 1999;24:156–158. doi: 10.1097/0003072-199903000-00002
- Kulhanek J, Movahed A. Uptake of technetium 99m HDP in cardiac amyloidosis. Int J Cardiovasc Imaging. 2003;19:225–227.
- Lee SP, Lee ES, Choi H, Im HJ, Koh Y, Lee MH, Kwon JH, Paeng JC, Kim HK, Cheon GJ, Kim YJ, Kim I, Yoon SS, Seo JW, Sohn DW. 11C-Pittsburgh B PET imaging in cardiac amyloidosis. *JACC Cardiovasc Imaging*. 2015;8:50– 59. doi: 10.1016/j.jcmg.2014.09.018
- Kero T, Lindsjö L, Sörensen J, Lubberink M. Accurate analysis and visualization of cardiac (11)C-PIB uptake in amyloidosis with semiautomatic software. J Nucl Cardiol. 2016;23:741–750. doi: 10.1007/s12350-015-0149-9
- Osborne DR, Acuff SN, Stuckey A, Wall JS. A routine PET/CT protocol with streamlined calculations for assessing cardiac amyloidosis using (18)F-florbetapir. Front Cardiovasc Med. 2015;2:23. doi: 10.3389/fcvm.2015.00023
- Nakata T, Shimamoto K, Yonekura S, Kobayashi N, Sugiyama T, Imai K, limura O. Cardiac sympathetic denervation in transthyretin-related familial amyloidotic polyneuropathy: detection with iodine-123-MIBG. J Nucl Med. 1995;36:1040–1042.
- Delahaye N, Dinanian S, Slama MS, Mzabi H, Samuel D, Adams D, Merlet P, Le Guludec D. Cardiac sympathetic denervation in familial amyloid polyneuropathy assessed by iodine-123 metaiodobenzylguanidine scintigraphy and heart rate variability. *Eur J Nucl Med.* 1999;26:416–424.
- Hongo M, Urushibata K, Kai R, Takahashi W, Koizumi T, Uchikawa S, Imamura H, Kinoshita O, Owa M, Fujii T. Iodine-123 metaiodobenzylgua-

nidine scintigraphic analysis of myocardial sympathetic innervation in patients with AL (primary) amyloidosis. *Am Heart J.* 2002;144:122–129. doi: 10.1067/mhj.2002.123115

- 66. Noordzij W, Glaudemans AW, van Rheenen RW, Hazenberg BP, Tio RA, Dierckx RA, Slart RH. (123)I-Labelled metaiodobenzylguanidine for the evaluation of cardiac sympathetic denervation in early stage amyloidosis. *Eur J Nucl Med Mol Imaging*. 2012;39:1609–1617. doi: 10.1007/s00259-012-2187-8
- Quarta CC, Gonzalez-Lopez E, Gilbertson JA, Botcher N, Rowczenio D, Petrie A, Rezk T, Youngstein T, Mahmood S, Sachchithanantham S, Lachmann HJ, Fontana M, Whelan CJ, Wechalekar AD, Hawkins PN, Gillmore JD. Diagnostic sensitivity of abdominal fat aspiration in cardiac amyloidosis. *Eur Heart J.* 2017;38:1905–1908. doi: 10.1093/eurheartj/ehx047
- Adams D, Suhr OB, Hund E, Obici L, Tournev I, Campistol JM, Slama MS, Hazenberg BP, Coelho T; European Network for TTR-FAP (ATTReuNET). First European consensus for diagnosis, management, and treatment of transthyretin familial amyloid polyneuropathy. *Curr Opin Neurol.* 2016;29(suppl 1):S14–S26. doi: 10.1097/WCO.00000000000289
- Merlini G, Lousada I, Ando Y, Dispenzieri A, Gertz MA, Grogan M, Maurer MS, Sanchorawala V, Wechalekar A, Palladini G, Comenzo RL. Rationale, application and clinical qualification for NT-proBNP as a surrogate end point in pivotal clinical trials in patients with AL amyloidosis. *Leukemia*. 2016;30:1979–1986. doi: 10.1038/leu.2016.191
- Lavatelli F, Albertini R, Di Fonzo A, Palladini G, Merlini G. Biochemical markers in early diagnosis and management of systemic amyloidoses. *Clin Chem Lab Med.* 2014;52:1517–1531. doi: 10.1515/cclm-2014-0235
- Kumar S, Dispenzieri A, Lacy MQ, Hayman SR, Buadi FK, Colby C, Laumann K, Zeldenrust SR, Leung N, Dingli D, Greipp PR, Lust JA, Russell SJ, Kyle RA, Rajkumar SV, Gertz MA. Revised prognostic staging system for light chain amyloidosis incorporating cardiac biomarkers and serum free light chain measurements. J Clin Oncol. 2012;30:989–995. doi: 10.1200/JCO.2011.38.5724
- 72. Cappelli F, Baldasseroni S, Bergesio F, Perlini S, Salinaro F, Padeletti L, Attanà P, Paoletti Perini A, Moggi Pignone A, Grifoni E, Fabbri A, Marchionni N, Gensini GF, Perfetto F. Echocardiographic and biohumoral characteristics in patients with AL and TTR amyloidosis at diagnosis. *Clin Cardiol.* 2015;38:69–75. doi: 10.1002/clc.22353
- Pinney JH, Whelan CJ, Petrie A, Dungu J, Banypersad SM, Sattianayagam P, Wechalekar A, Gibbs SD, Venner CP, Wassef N, McCarthy CA, Gilbertson JA, Rowczenio D, Hawkins PN, Gillmore JD, Lachmann HJ. Senile systemic amyloidosis: clinical features at presentation and outcome. J Am Heart Assoc. 2013;2:e000098. doi: 10.1161/JAHA. 113.000098
- Grogan M, Scott CG, Kyle RA, Zeldenrust SR, Gertz MA, Lin G, Klarich KW, Miller WL, Maleszewski JJ, Dispenzieri A. Natural history of wild-type transthyretin cardiac amyloidosis and risk stratification using a novel staging system. J Am Coll Cardiol. 2016;68:1014–1020. doi: 10.1016/j.jacc.2016.06.033
- Gillmore JD, Damy T, Fontana M, Hutchinson M, Lachmann HJ, Martinez-Naharro A, Quarta CC, Rezk T, Whelan CJ, Gonzalez-Lopez E, Lane T, Gilbertson JA, Rowczenio D, Petrie A, Hawkins PN. A new staging system for cardiac transthyretin amyloidosis. *Eur Heart J.* 2018;39:2799– 2806. doi: 10.1093/eurheartj/ehx589